Giant linear syringocystadenoma papilliferum on scalp

Sir,

A 20-year-old woman, mentally retarded, was brought to the clinic of dermatology with a lesion on left-sided occipital part of the scalp for about 1 year. The lesion was pruritic, bleeding frequently, and increasing in size continuously.

An examination of her scalp showed a linear lesion, highly elevated, moist, fetid, vegetated and pinkish, measuring $8 \times 3 \times 2$ cm in diameter, on the left side of the occiput with an extension to the nape of her neck [Figure 1]. A tender lymph node was found in the posterolateral cervical chain. All her routine laboratory tests were within normal limit, with the exception of hypochromic, microcytic anemia. An incisional skin biopsy, with differential diagnoses of organoid nevus, syringocystadenoma papilliferum, leishmaniasis and warty tuberculosis was performed. Histopathological examination revealed a cystic structure in the epidermis containing numerous papillary projections extending into the lumen of cystic structure. These papillary projections were lined by granular epithelium, consisting of two rows of cells. With this finding, the diagnosis of syringocystadenoma papilliferum (SCAP) was made [Figure 2].

The patient was referred to the general surgeon for total excision of the tumor. Histopathological examination of the total lesion reconfirmed the diagnosis of SCAP, without any malignant transformation and any association with sebaceous nevus. After a 3-month follow-up, no evidence of recurrence was seen.

SCAP is a benign adnexal tumor originating from sweat glands.^[1] The lesions evolve either de novo or, less frequently, from a sebaceous nevus.^[2] SCAP is predominantly a childhood tumor. In about half of those affected, it is present at birth, and in a further 15%–30%, the tumor develops before puberty.^[2] SCAP has a varied clinical appearance, usually presents as a hairless, single nodule on the scalp, but a small papular form is also known.^[2,3] In addition to the head and neck, the involvement of other anatomic locations

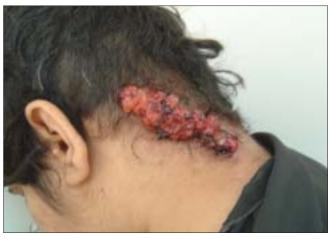

Figure 1: Giant and linear lesion of syringocystadenoma papilliferum on the scalp

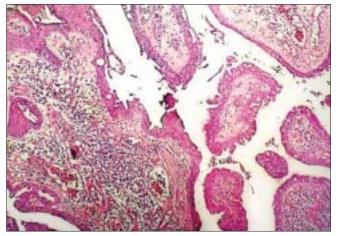

Figure 2: Syringocystadenoma papilliferum. The papillary projections are lined by two rows of cells (H & E, ×100)

are well documented but uncommon.^[2,4] The lesions of SCAP measure between 1 and 3 cm in diameter^[3] and all published cases of nodular SCAP have to date measured <4 cm in diameter.^[4] A vast majority of SCAPs are solitary lesions, and linear arrangement of these lesions is particularly rare.^[5] In 2001, Patterson *et al.*, described that there had been only eight previous cases of linear SCAP. Five of these most recently reported cases occurred on the chest, left arm, neck and right thigh.^[5] In contrast to the diverse clinical appearances, the histology of SCAP is uniform and characteristic, offering a reliable tool for the diagnosis.^[2]

Four characteristic features in the present case encouraged us to report it. These include linear arrangement, giant size, de novo development and no evidence of malignant transformation, despite large dimensions of the tumor.

Reza Yaghoobi, Sara Hashem Zadeh, Abdoul Hassan Talaie Zadeh¹

Departments of Dermatology and ¹Surgery, Jondi Shapour University of Medical Sciences, Ahwaz, Iran

Address for correspondence: Dr. Reza Yaghoobi, Department of Dermatology, Emam Khomeini Hospital, 61335, Ahwaz, P.O.Box: 61335 – 4156 Iran. E-mail: yaghoobi_rz@yahoo.com

DOI: 10.4103/0378-6323.51265 - PMID: 19439899

REFERENCES

- 1. Toshiyuki Y, Akira M. Syringocystadenoma papilliferum arising on the thigh without connection to the overling epidermis. Am J Dermatopathol 2008;30:84-5.
- Karg E, Korom I, Varga E, Ban G, Turi S. Congenital syringocystadenoma papilliferum. Pediatr Dermatol 2008;25:132-3.
- 3. Laxmisha C, Thappa DM, Mishra MM, Verma SK. Linear syringocystadenoma papilliferum of the scalp. J Eur Acad Dermatol Venereol 2007;21:275-6.
- 4. Kaehler KC, Lange-asschenfeldt B, Proksh E, Hauschild A. Giant naevoid syringocystadenoma papilliferum. Acta Derm Venereol 2005;85:453-4.
- 5. Patterson JW, Straka BF, Wick MR. Linear syringocystadenoma papilliferum of the thigh. J Am Acad Dermatol 2001;45:139-41.