
Wandering Spleen with Splenic Vein Thrombosis: A Case Report

M S Ismael

Mubende regional referral Hospital, Uganda

Correspondence to: Dr. M S Ismail, Email: ahlazhar@gmail.com**Introduction**

A wandering spleen is a rare clinical occurrence with fewer than 500 cases reported and an incidence of less than 0.2%^{1, 2}. The spleen is an important component of the reticuloendothelial system, which is involved in immunological defence and can serve as a storage site for red blood cells³. The spleen is normally supported by the gastrosplenic, splenorenal and splenocolic ligaments, whereby failure of attachment of these ligaments to the spleen's overlying peritoneum results in a hypermobile spleen^{3, 4}. All cases of a wandering spleen have been found associated with a long splenic pedicle which consists of the splenic vessels and the tail of the pancreas²⁻⁴. A wandering spleen can be either congenital or acquired. In the congenital condition the ligaments fail to develop properly, whereas in the acquired form the hormonal effects of pregnancy and abdominal wall laxity are proposed as determining factors⁵⁻⁷. In addition, failure of fusion of the dorsal mesogastrium during foetal development resulting in the characteristic long vascular pedicle has been attributed⁸. However, the precise aetiology of the wandering spleen is not known².

Key words: Spleen, wandering, splenic, vein, thrombosis**DOI:** <http://dx.doi.org/10.4314/ecajs.v21i3.18>**Case Report**

A 15-year-old girl, presented to the emergency department with a longstanding history of central abdominal pain which had worsened in the last 3 days, she described as a tight band spanning from her right lumbar region to her left lumbar flank. The pain was associated with a swelling in the umbilical area and exacerbated by movement and eating. There was associated vomiting; clear vomitus and no haematemesis. Her bowels were opening regularly and there was no reported blood in her stools. Her past medical history entailed oesophageal gastric reflux with no history of haematemesis.

On examination, she appeared in discomfort, was afebrile but had a tachycardia of 100beats per minute, with otherwise normal cardiorespiratory function. Her abdomen was soft, with a mass and localised tenderness in the umbilical area. On admission her haemoglobin was 11.7g/dL, white cell count $16.6 \times 10^9/L$, neutrophils $14.8 \times 10^9/L$, her renal, liver function, amylase and lactate were within normal limits. An abdominal ultra sound scan was ordered to describe the mass in the umbilical region and according to the sonographer he pointed the echo texture and pattern of the mass was consistent with those of a spleen and he concluded an ectopic spleen. A chest radiograph was normal.

She was resuscitated with intravenous fluids, given analgesia, antiemetics and started on prophylactic antibiotics. She was prepared for urgent laparotomy. An infarcted wandering spleen was found in her mid-abdomen. Her spleen was enlarged to 20cm at its maximum diameter due to venous congestion and resultant infarction. There were no ligamentous attachments to her spleen and the tail of her pancreas was attached to the hilar vessels of her spleen which were on a long mesentery. The infarct was probably due to recurrent torsion and splenic vein thrombosis. Patient was managed on antibiotics, maintenance intravenous fluids and analgesics on first postoperative day. Second postoperative day oral feeding was started, there were no eventualities and the patient was discharged from hospital on the fifth postoperative day.



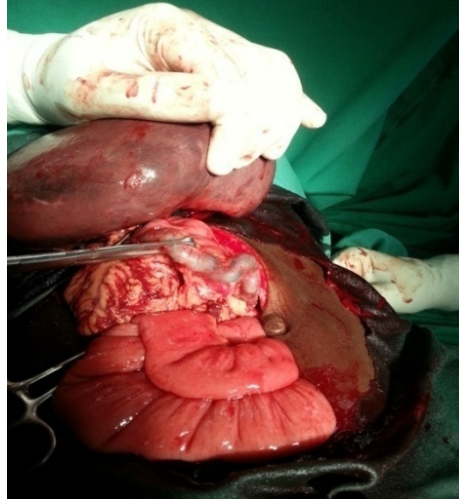

Figure 1. shows a haemostat applied on to the splenic hilum and a babcock applied on the splenic vein with blood clots inside.

Discussion

A literature review by Buehner and Baker³ showed that patients most commonly presented with: an asymptomatic mass, in the subacute setting with nonspecific gastrointestinal complaints and could also present with an acute abdomen. The use of biochemical blood tests has been found to be nonspecific in terms of helping with diagnosis³.

Symptoms may remain quiescent over long periods, but complications are related to torsion or compression of abdominal organs³. These can include pancreatitis, bowel obstruction, gastric volvulus, gastric and duodenal compression and most commonly splenic infarction⁷. Splenomegaly is usually a result of torsion of the pedicle and splenic sequestration.

A wandering spleen usually presents between the ages of 20 and 40 years, being more common in women. Children make up one-third of cases, with an equal preponderance in boys and girls under 10 years^{9,10}. US imaging with duplex scanning can be used as an initial mode of imaging which can show the position of the wandering spleen with concomitant replacement of bowel in the left upper quadrant⁷. CT contrast imaging is the preferred mode of investigation, with the contrast helping to elucidate the viability of the spleen^{6,7}. The most characteristic finding is the absence of the spleen in its normal position and an ectopic mass found somewhere else in the abdomen or pelvis⁶. The whirl sign of the splenic pedicle and surrounding fat is specific for splenic torsion as was the case with our patient^{5,6}. Splenopexy is the treatment of choice if the spleen is not infarcted but a splenectomy proceeding detorsion is necessary if there is any sign of infarction^{3, 11-13}. This should be appropriately followed up by the prophylactic vaccines against postsplenectomy sepsis syndrome. Ideally they should be administered before surgery; however, in emergencies this is not always possible.

Conclusions

The wandering spleen is a rare differential diagnosis of an acute abdomen but must be considered if a patient presents with abdominal pain associated with a palpable mass and displacement of bowel loops to the left upper quadrant. The best method of confirming the diagnosis seems to be a CT scan, however, US imaging is an equally helpful modality.

References

1. Raissaki M, Prassopoulos P, Daskalogiannaki M, Magkanas E, Gourtsoyiannis N: Acute abdomen due to torsion of wandering spleen: CT diagnosis. *Eur Radiol* 1998, **8**:1409-1412. [PubMed Abstract](#) | [Publisher Full Text](#)

2. Satydas T, Nasir N, Bradpiece HA: Wandering spleen: case report and literature review. J R Coll of
3. Buehner M, Baker MS: The wandering spleen.
Surg Gynecol Obstet 1992, 175:373. [PubMed Abstract](#)
4. Desai DC, Hebra A, Davidoff AM, Schnauffer L: Wandering spleen: a challenging diagnosis. South Med J 1997, 90:439. [PubMed Abstract](#) | [Publisher Full Text](#)
5. Gomez D, Patel R, Rahman SH, Guthrie JA, Menon KV: Torsion of a wandering spleen associated with congenital malrotation of the gastrointestinal tract.
Int J Radiol 2006, 5:1.
6. Ben Elya A, Zissinb R, Copela L, Vassermana M, Hertz M, Gottlieb P, Gayera G: The wandering spleen: CT findings and possible pitfalls in diagnosis.
Clin Radiol 2006, 61:954-958. [PubMed Abstract](#) | [Publisher Full Text](#)
7. Karmazyn B, Steinberg R, Gayer G, Grozovski S, Freud E, Kornreich L: Wandering spleen-the challenge of ultrasound diagnosis: report of 7 cases.
J Clin Ultrasound 2005, 33:9.
8. Allen KB, Gay BB Jr, Skandalakis JE: Wandering spleen: anatomic and radiologic considerations.
South Med J 1992, 85:976-984. [PubMed Abstract](#) | [Publisher Full Text](#)
9. Dawson JH, Roberts NG: Management of the wandering spleen.
Aust N Z J Surg 1994, 64:441-444. [PubMed Abstract](#) | [Publisher Full Text](#)
10. Steinberg R, Karmazyn B, Dlugy E, Gelber E, Freud E, Horev G, Zer M: Clinical presentation of wandering spleen. J Pediatr Surg 2002, 37:30.
11. Steele RD: A torted pelvic spleen.
Aust N Z J Surg 1988, 58:157-159. [PubMed Abstract](#) | [Publisher Full Text](#)
12. Rodkey ML, Macknin ML: Pediatric wandering spleen: case report and review of the literature.
Clin Pediatr (Phila) 1992, 31:289-294. [PubMed Abstract](#) | [Publisher Full Text](#)
13. Gunning KA, Rosenberg IL: Symptomatic wandering spleen. Br J Surg 1993, 80:93.
[PubMed Abstract](#) | [Publisher Full Text](#)