

Case Report

Malignant Mixed Epithelial Tumour of Ovary-Serous Papillary Cystadenocarcinoma and Transitional Cell Carcinoma with Tubo-Ovarian Torsion: A Rare Tumour with Rare Presentation

Shashikant ADLEKHA¹, Tandra CHADHA²

Submitted: 31 Jul 2012
Accepted: 18 Sep 2012

¹ Department of Pathology, Sree Narayana Institute of Medical Sciences, Ernakulam-483594, Kerala, India

² Department of Microbiology, Sree Narayana Institute of Medical Sciences, Ernakulam-483594, Kerala, India

Abstract

Ovarian torsion can be associated with various pathophysiological factors. Most commonly, benign epithelial ovarian tumours present with torsion. We present an unusual case of mixed malignant epithelial ovarian tumour with a predominant component of high-grade serous cystadenocarcinoma (85%) and transitional cell carcinoma (TCC) (15%) in a patient who presented with acute lower abdomen. The tumour was associated with tubo-ovarian torsion.

Keywords: malignant epithelial neoplasms, torsion abnormality, acute abdomen, serous carcinoma, transitional cell carcinoma

Introduction

Ovarian torsion is one of the significant causes of acute lower abdomen in women. The clinical presentation is vague and non-specific and necessitates urgent diagnosis and surgical intervention to save the adnexa from getting infarcted. Ovarian tumours, more commonly benign and rarely malignant, are implicated in torsion. Mixed epithelial tumours account for less than 4% (reported incidence varies from 0.5% to 4%) of all ovarian epithelial tumours, and incidence of mixed malignant epithelial tumour is much rarer (1). As the behaviour of the tumour depends on the predominant component in mixed malignant tumours, it is imperative to rule out a mixed carcinoma in the ovarian neoplasm specimen by sectioning multiple areas and evaluating them microscopically.

Case Report

A 55-year-old post-menopausal female presented with sudden onset acute lower abdominal pain. Greyscale and colour Doppler ultrasonography of the abdomen showed a "whirlpool appearance" and suggested left tubo-ovarian torsion with no evidence of enlarged lymph nodes or any lesion in the liver, kidney,

or bladder. Emergency surgery was performed and the left tubo-ovarian mass was sent for histopathological examination. The left ovary measured 6 × 2.5 × 1 cm and showed marked haemorrhage and infarction on its surface. On sectioning the ovary, a unilocular cyst, with the major portion infarcted, and a grey-white solid area (Figure 1) were seen amidst the infarcted area. The solid area did not show any papillary processes. Multiple sections were taken from the grey-white solid areas of the ovary. The fallopian tube measured 4 cm in length and was grossly infarcted over the majority of its area. Sections (Figure 2,3) from the infarcted portion of the fallopian tube and ovary and the grey-white solid areas of the ovary showed the tumour to be a mixed malignant epithelial ovarian tumour (high-grade serous and high-grade transitional cell carcinoma (TCC), associated with tubo-ovarian torsion. The serous carcinoma component showed fine and irregularly branching papillae lined with malignant cuboidal to columnar epithelial cells of high nuclear grade and presence of mitoses. Occasional slit-like or irregular glands and solid components of serous adenocarcinoma were also seen. The TCC component showed undulating bands, a diffuse pattern, and occasional broad

Figure 1: Cut open specimen of ovary showing marked degree of infarction and focal grey white solid area (red arrow).

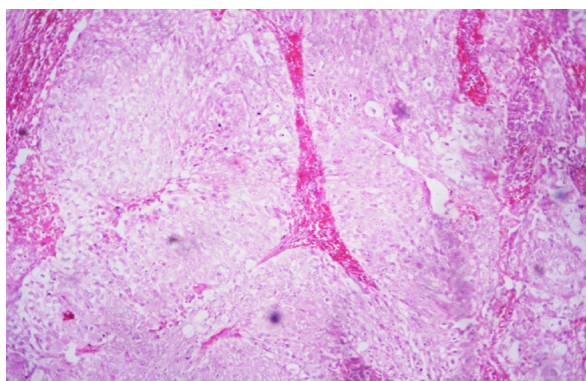

Figure 2: Section showing closely packed malignant transitional cell nests (Haematoxylin and eosin, 100× magnification).

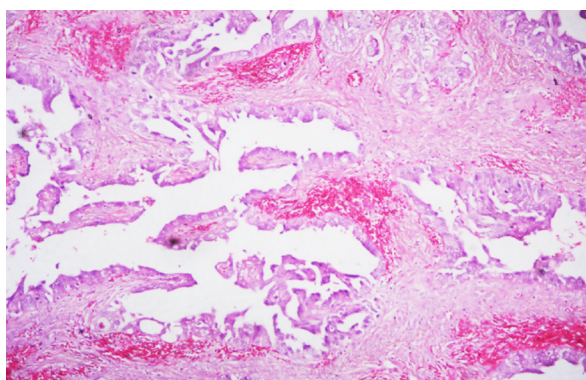

Figure 3: Section showing a cystic cavity lined by proliferating papillae and micro papillae of serous adenocarcinoma with invasion of stroma by solid nests and glandular structures- (Haematoxylin and eosin, 100× magnification).

papillae lined with cells with clear to oxyphilic cytoplasm, a marked degree of anisonucleosis, and prominent nucleoli in many of the cells. Serous carcinoma accounted for 85% and TCC accounted for 15% of the mixed epithelial ovarian tumour. Immunohistochemical studies of the sections revealed positive staining for CK7, WT1, and CA125, and negative staining for CK20, thus ruling out metastasis from extra-ovarian urothelial tumours. Benign transitional cell nests were not seen. Psammoma bodies were seen in a few sections. The patient was referred to the oncology unit for further management.

Discussion

Mixed epithelial ovarian tumours, by definition, are composed of admixtures of two or more of the five major cell types: serous, mucinous, endometrioid, clear cell, and Brenner/transitional. According to the World Health Organisation, the minor component must account for at least 10% of the tumour in a microscopic examination in order to be classified as a mixed tumour (1).

The origin of mixed epithelial ovarian tumours has been controversial. Kurman et al. (2) and Malpica et al. (3) have stated that ovarian cancers are of de novo origin. They divided ovarian cancers into type I and type II, based on their clinical behaviour. Type I includes low-grade endometrioid, clear cell, mucinous, and transitional carcinomas, which behave in an indolent manner and are confined to the ovary at the time of presentation. Type II tumours are highly aggressive, evolve rapidly, and present in advanced stages. They include high-grade serous carcinomas, undifferentiated carcinomas, and malignant mesodermal mixed tumours (carcinosarcoma). The frequent combinations encountered in mixed epithelial tumours include serous/endometrioid and serous/TCC types (4–7). The least differentiated component determines the tumour grade and the dominant cell type generally dictates behaviour (8).

It is quite important to identify the transitional cell component, as tumours with a predominant TCC component respond much better to chemotherapy compared to other surface epithelial tumours. Ovarian TCC is a rare subtype of epithelial ovarian cancer (9). Pure forms of TCC account for only 1% of surface epithelial carcinomas, mixed carcinomas with predominant TCC components account for 5%, and carcinomas with minor TCC components account for 3% (10). It is sometimes very difficult

to distinguish moderate-to-high-grade TCC from poorly differentiated serous carcinoma and undifferentiated carcinoma. TCCs are characterised by undulating thick bands and varied patterns, such as insular, trabecular, and even minor components of undifferentiated carcinoma. TCCs have broad papillae compared to the fine papillae found in serous carcinomas. In addition, TCCs are lined with cells, some of which have the transitional cell characteristics of pale and granular or oxyphilic cytoplasm, round to oblong nuclei with a single nucleolus or a longitudinal nuclear groove, and the presence of undulating bands lined with these cells. Immunostaining does not help to distinguish between TCC and poorly differentiated serous carcinomas, as TCC stains positively for all serous immunomarkers, such as CK7, CA125, and WT1, and negatively for all urothelial markers, such as uroplakin, thrombomodulin, and CK20. TCC also needs to be differentiated from the more common malignant Brenner tumour by the absence of benign Brenner tumour components/benign transitional cell nest and stromal calcification, compared to the presence of these components in malignant Brenner tumours.

Ovarian torsion usually occurs unilaterally in a pathologically enlarged ovary, and it is more common on the right side (60%). Torsion can involve the ovary alone, but it more commonly affects the ovary and oviduct (adnexal torsion). It frequently arises from one of many anatomic changes. Torsion is associated with ovarian tumour in 50–60% of cases. Dermoid tumours are the most common benign tumours associated with torsion. Malignant tumours are much less likely to be associated with torsion compared to benign tumours (11,12) due to the presence of cancerous adhesions that fix the ovary to surrounding tissue. Adnexal torsion is not limited to women of reproductive age (13); post-menopausal women with an adnexal mass may be affected with torsion. Approximately 17% of ovarian torsion patients present with sudden onset of severe unilateral lower abdominal pain that worsens intermittently over many hours. Early diagnosis of ovarian (adnexal) torsion is imperative, and colour Doppler ultrasonography has a vital role in the examination of women with lower abdominal and pelvic pain (14,15).

This case showed a varied and rare presentation of the much rarer surface epithelial ovarian tumour.

Acknowledgement

None.

Conflict of Interest

None.

Funds

None.

Authors' Contributions

Conception and design, drafting of the article, critical revision of the article for the important intellectual content, administrative, technical or logistic support, provision of study materials or patient and final approval of the article: SA, TC

Correspondence

Dr Shashikant Adlekha
MD Pathology (RDVV), DNB Pathology (National Board, New Delhi)
Department of Pathology
Sree Narayana Institute of Medical Sciences
North Kuthiyatode, Chalakka-683594
District: Ernakulam
Kerala, India
Tel: +9172-9305 2109
Fax: +048-4361 5523
Email: shuntyad@yahoo.co.in

References

1. Lee KR, Tavassoli FA, Prat J, Dietel M, Gersell DJ, Karseladze AI. Tumours of the ovary and the peritoneum: surface epithelial stromal tumours. In: Tavassoli FA, Devilee P, editors. *World Health Organisation Classification of Tumours of the Breast and Female Genital Organs*. Lyon (FR): IARC Press; 2003. p. 144.
2. Kurman RJ, Shih IeM. The origin and pathogenesis of epithelial ovarian cancer: a proposed unifying theory. *Am J Surg Pathol*. 2010;**34**(3):433–443.
3. Malpica A, Deavers MT, Lu K, Bodurka DC, Atkinson EN, Greshenson DM, et al. Grading ovarian serous carcinoma using a two-tier system. *Am J Surg Pathol*. 2004;**28**(4):496–504.
4. Prat J. Ovarian endometrioid clear cell, Brenner's and rare epithelial stromal tumours. In: Robboy JS, Mutter LG, editors. *Robboy's Pathology of the Female Reproductive Tract*. 2nd ed. Churchill Livingstone (CA): Elsevier; 2009. p. 684.
5. Kong SC, Longacre AT, Hendrick RM. Pathology. In: Berek, Jonathan S, editors. *Berek and Hacker's Gynecologic Oncology*. 5th ed. Philadelphia (US): Lippincott Williams and Wilkins; 2010. p. 192.

6. Chu SC, Rubin CS. Ovarian cancer: Epidemiology, Staging and Clinical Characteristics. In: Bristow RE, Karlan BY, editors. *Surgery for Ovarian Cancer: Principles and Practice*. Lancaster (UK): Parthenon Publishing Group; 2006. p. 1–38.
7. Chenevert J, Bessette P, Plante M, Tetu B, Dube V. Mixed ovarian large cell neuroendocrine carcinoma, mucinous adenocarcinoma and teratoma: a report of two cases and review of the literature. *Pathol Res Pract*. 2009;**205**(9):657–661.
8. Tornos C, Silva EG, Khurana SM, Burke TW. High stage endometroid carcinoma of the ovary. Prognostic significance of the pure versus mixed histologic types. *Am J Surg Pathol*. 1994;**18**(7):687–693.
9. Tazi E, Lalya I, Tazi M, Ahellal Y, M'rabti H, Errihani H. Transitional cell carcinoma of the ovary: a rare case and review of literature. *World J Surg Oncol*. 2010;**8**:98–101.
10. Silva EG, Robey-Cafferty SS, Smith TL, Gershenson DM. Ovarian carcinomas with transitional cell carcinoma pattern. *Am J Clin Pathol*. 1990;**93**(4):457–465.
11. Varras M, Tsikini A, Polyzos D, Samara Ch, Hadjopoulos G, Akrivis Ch. Uterine adnexal torsion: pathologic and gray-scale ultrasonographic findings. *Clin Exp Obstet Gynecol*. 2004;**31**(1):34–38.
12. Sommerville M, Grimes DA, Koonings PP, Campbell K. Ovarian neoplasms and the risk of adnexal torsion. *Am J Obstet Gynecol*. 1991;**164**(2):577–578.
13. Koonings PP, Grimes DA. Adnexal torsion in postmenopausal women. *Obstet Gynecol*. 1989;**73**(1):11–12.
14. Fleischer AC, Stein SM, Cullinan JA, Warner MA. Color Doppler sonography of adnexal torsion. *J Ultrasound Med*. 1995;**14**(7):523–528.
15. Pena JE, Ufberg D, Cooney N, Denis AL. Usefulness of Doppler sonography in the diagnosis of ovarian torsion. *Fertil Steril*. 2000;**73**(5):1047–1050.